Membre supérieur – complexe épaule

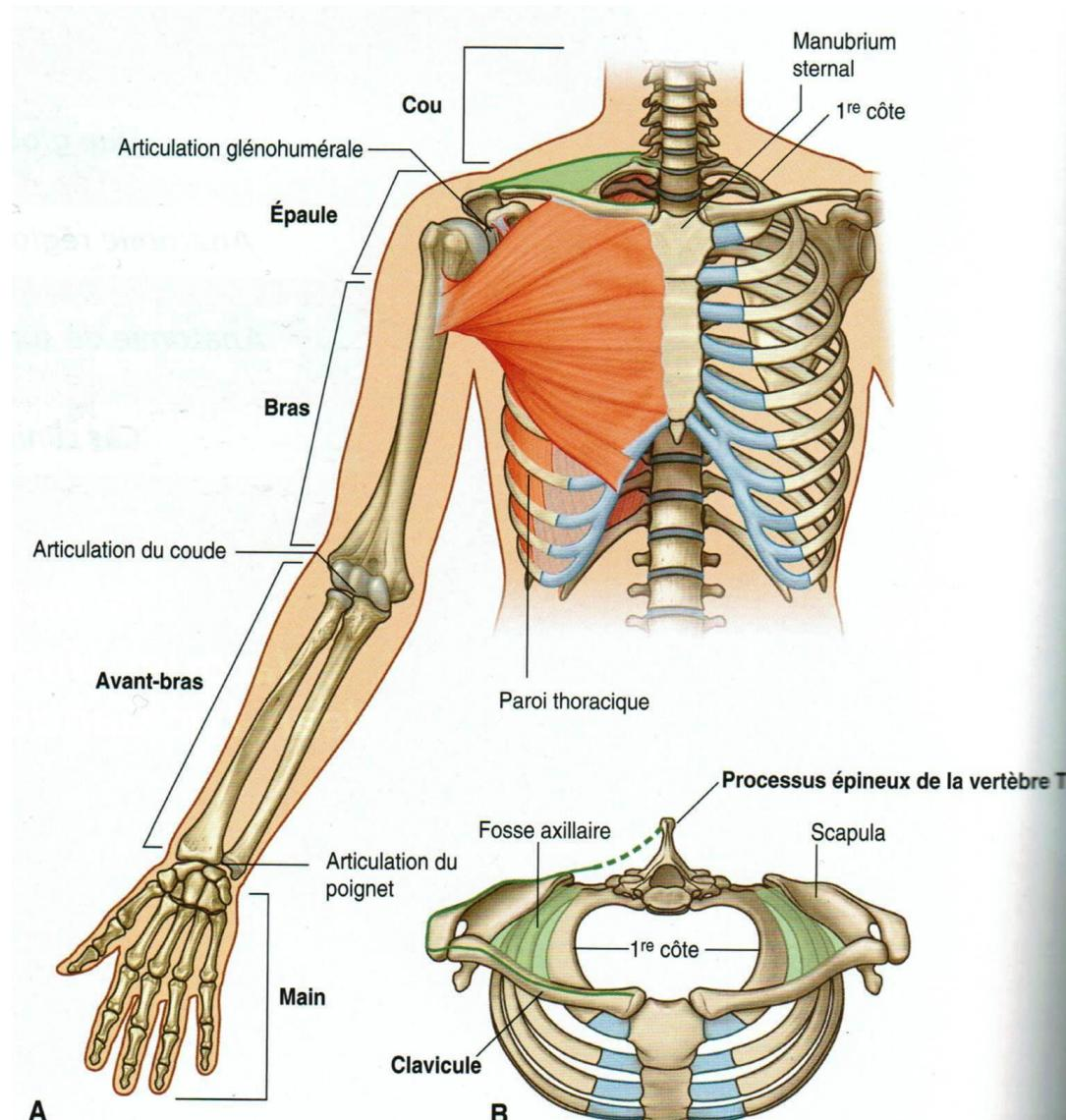

Membre supérieur. **A.** Vue antérieure du membre supérieur. **B.** Vue supérieure de l'épaule.

Ostéologie - clavicule



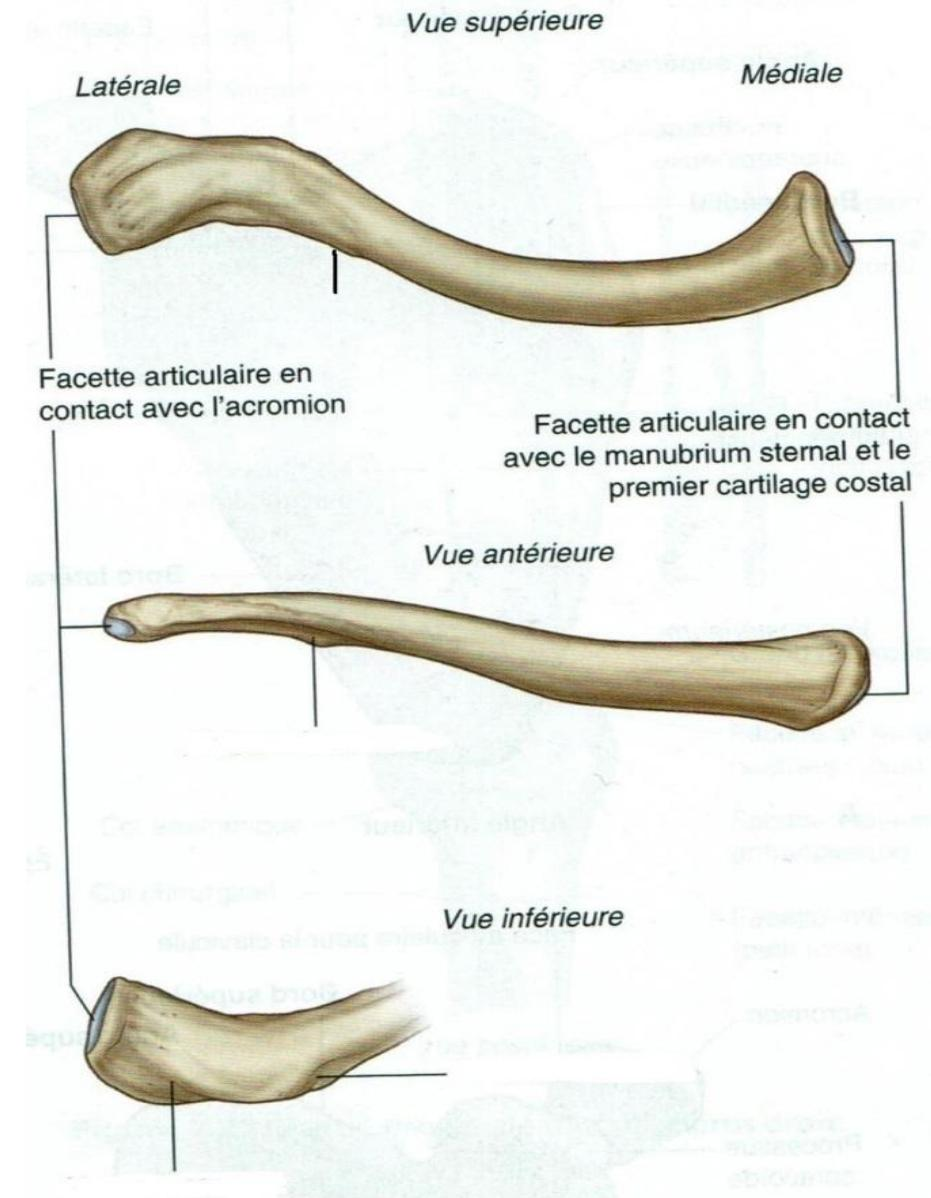

Ostéologie – scapula ant



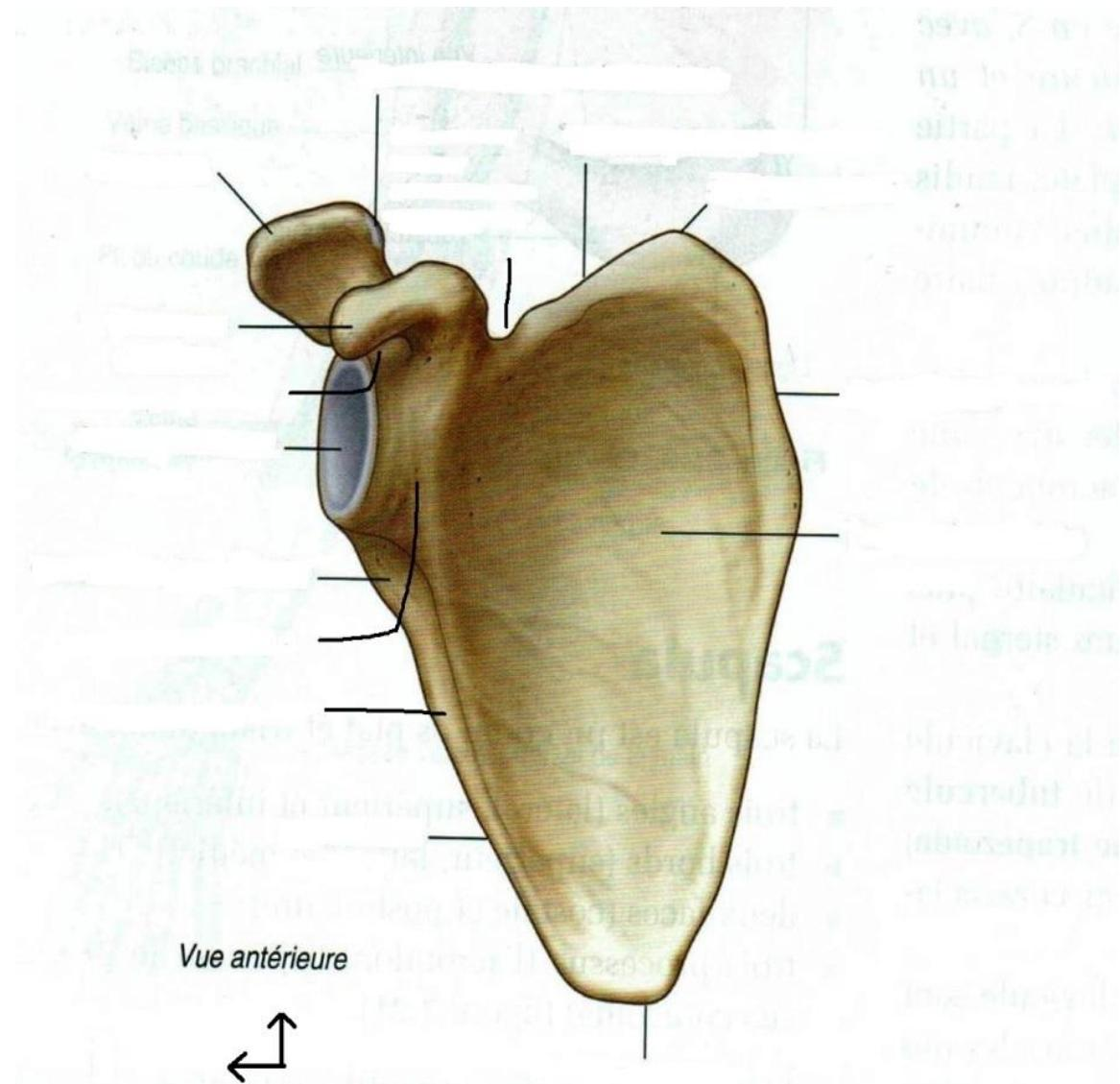

Ostéologie – scapula post

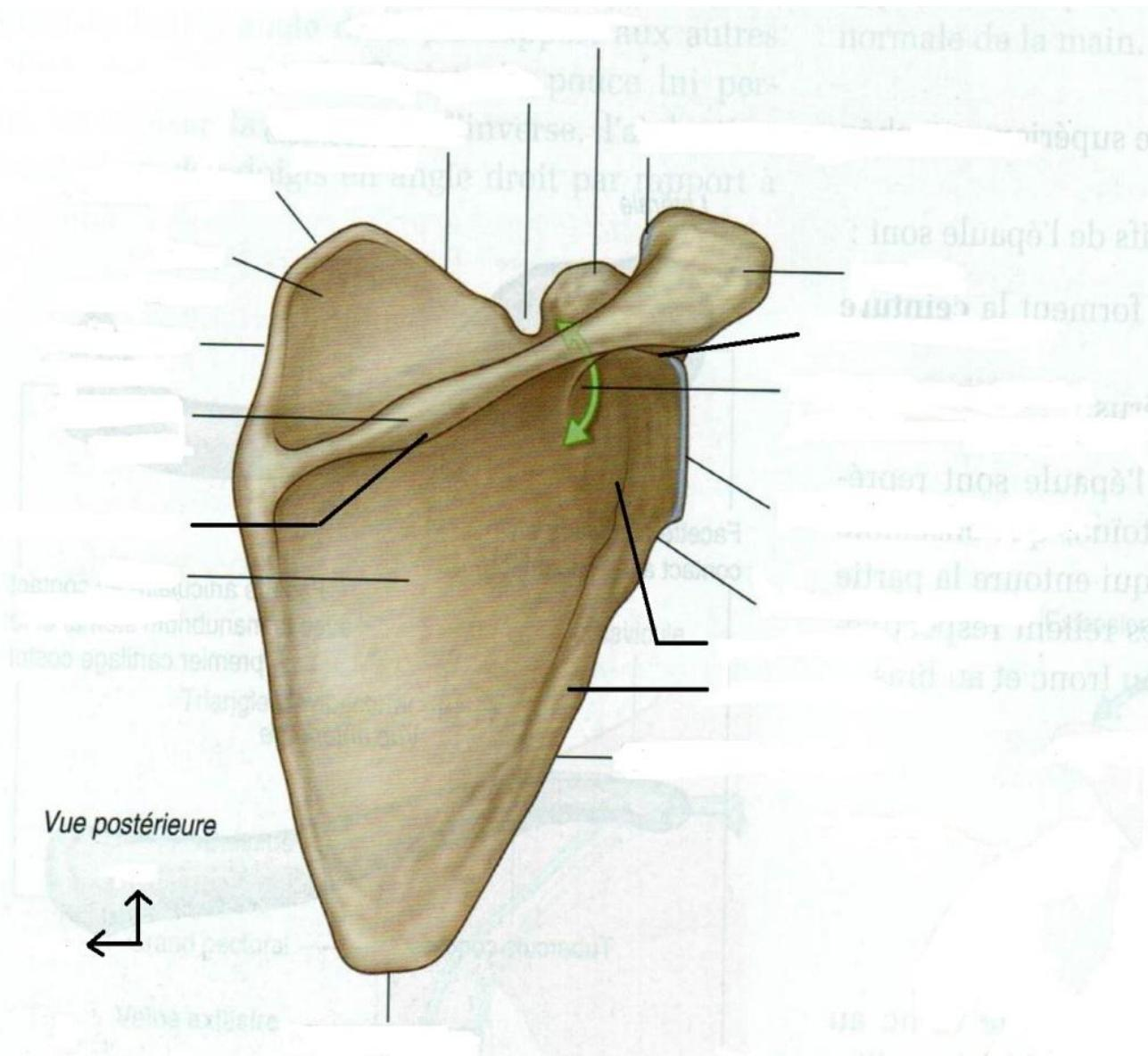

Ostéologie – scapula lat

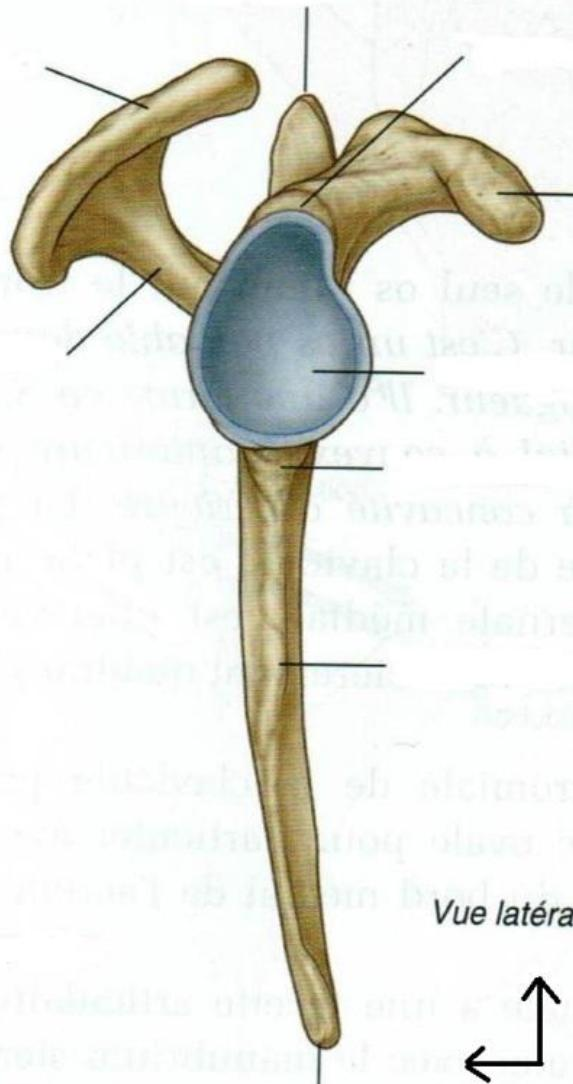

Ostéologie – humérus ext. sup

Ant et lat



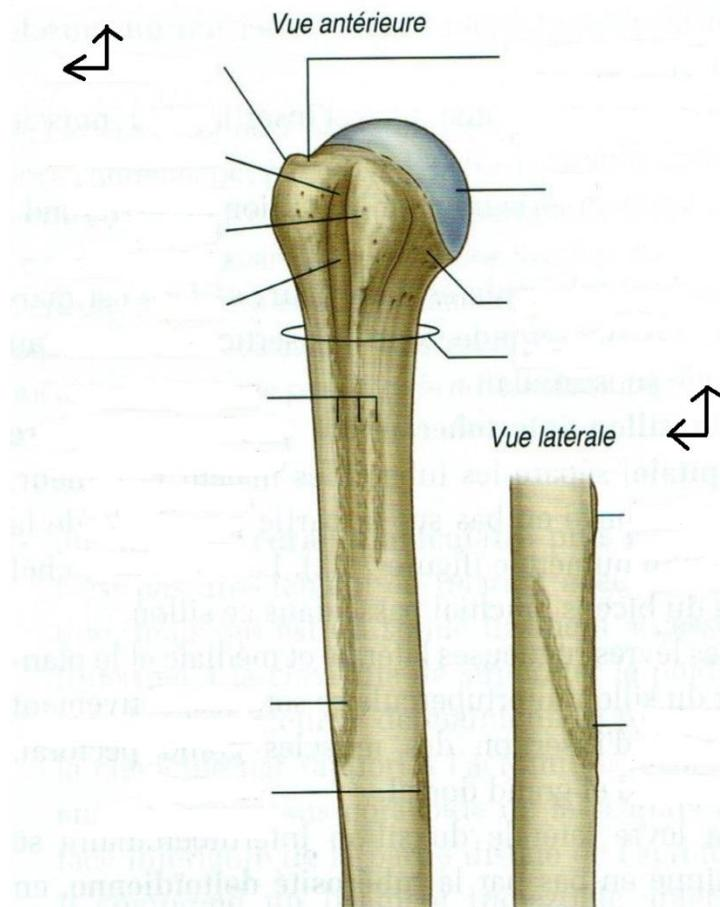

Post



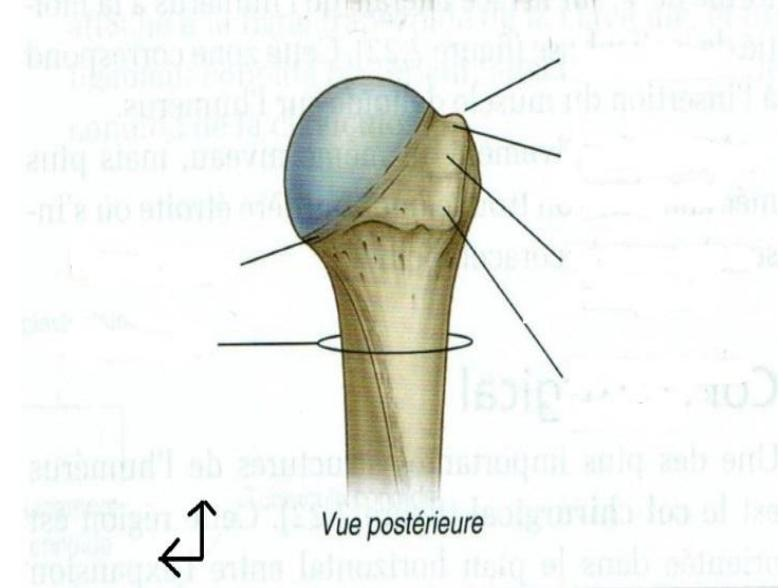

Arthrologie – sterno-costo-claviculaire



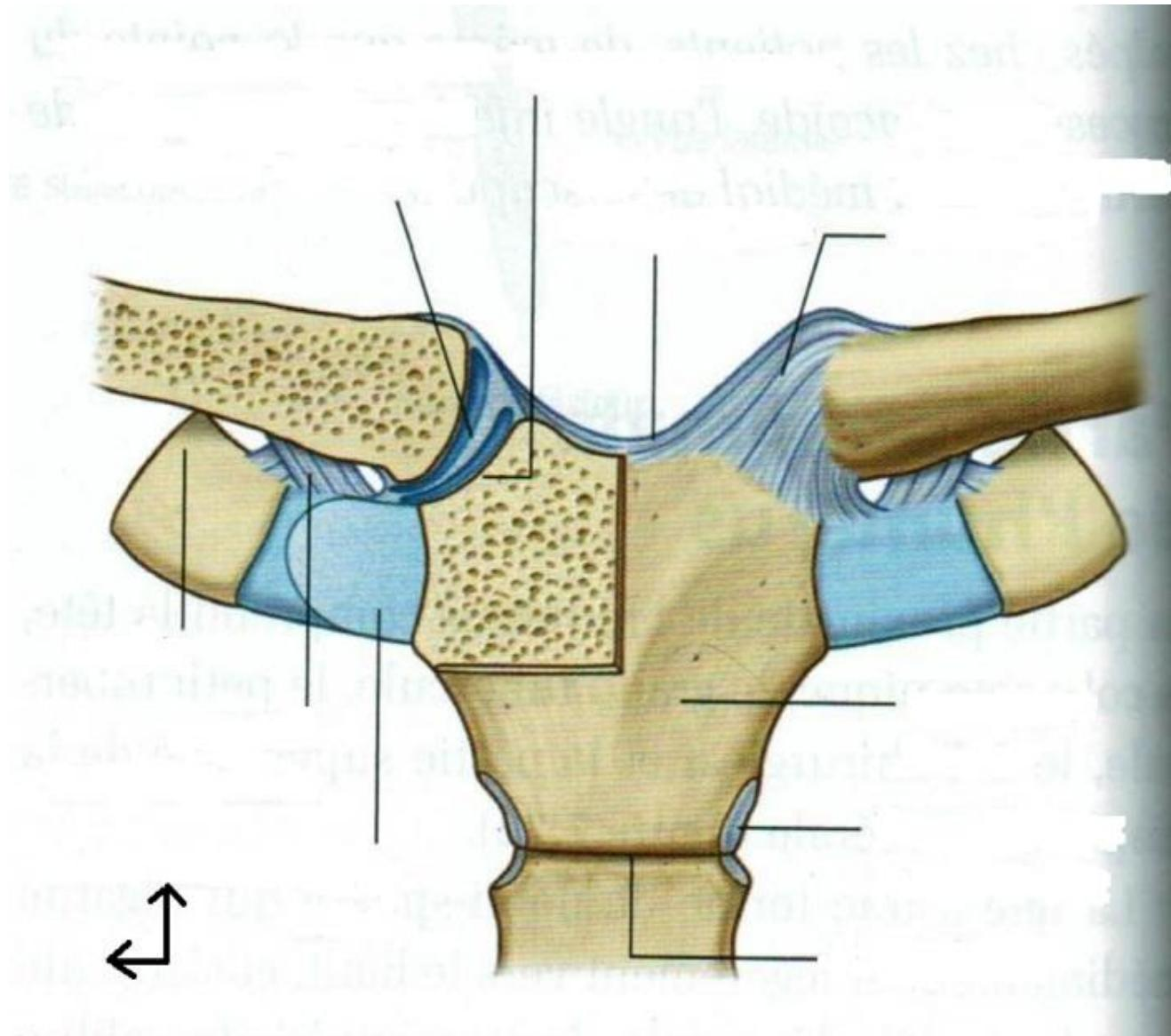

Arthrologie – acromio-claviculaire



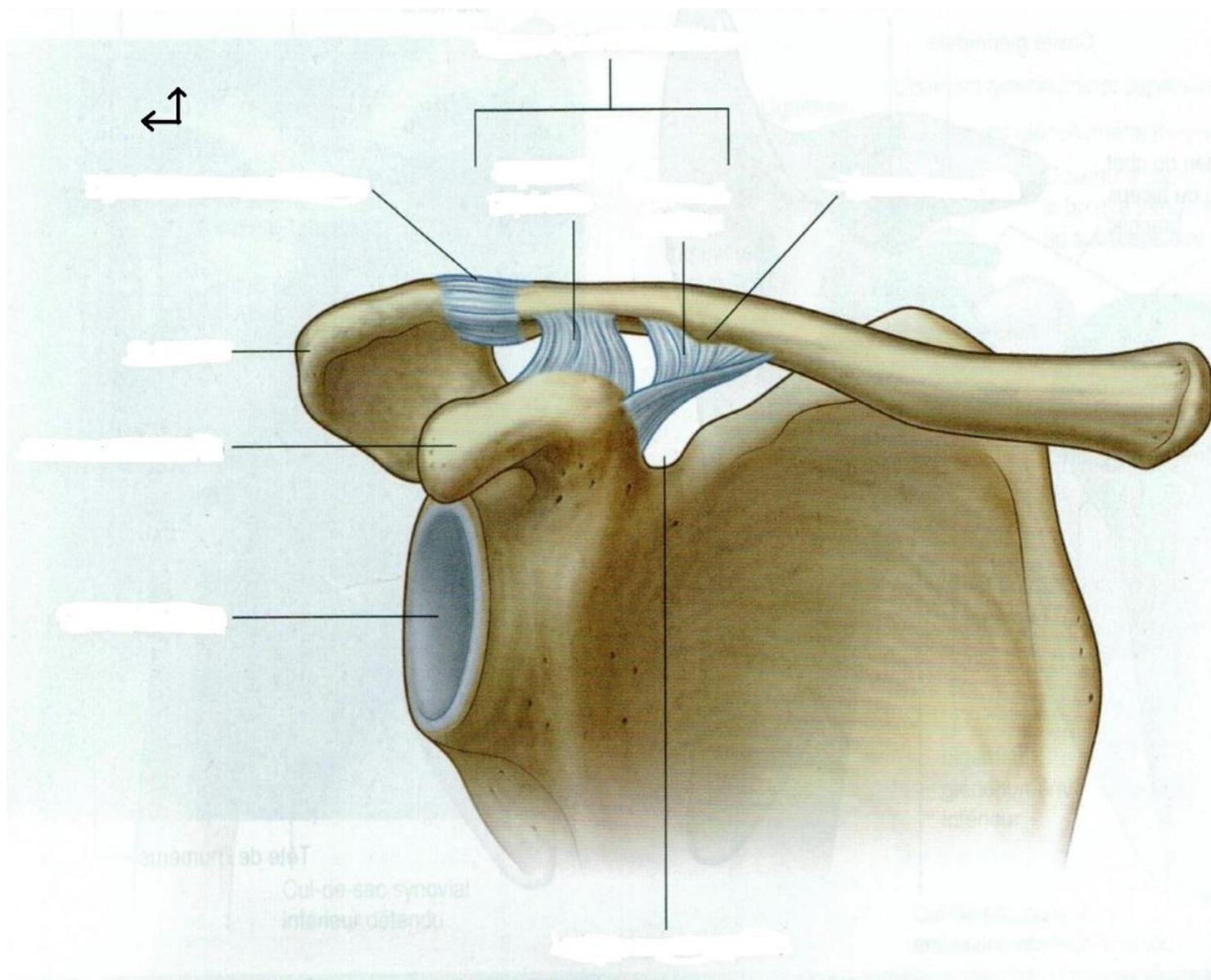

Arthrologie – « scapulo-thoracique »



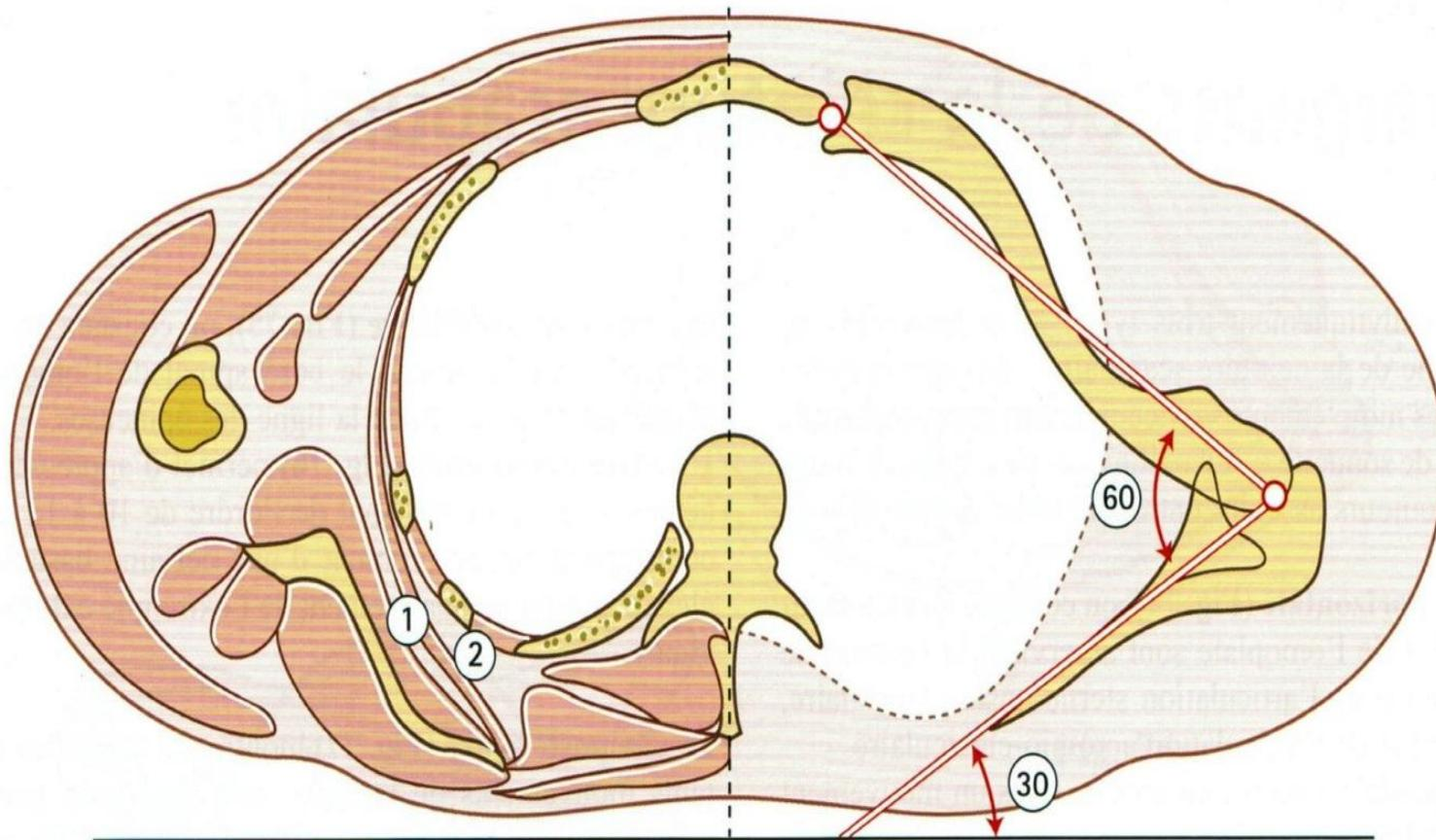

Arthrologie – gléno-humérale



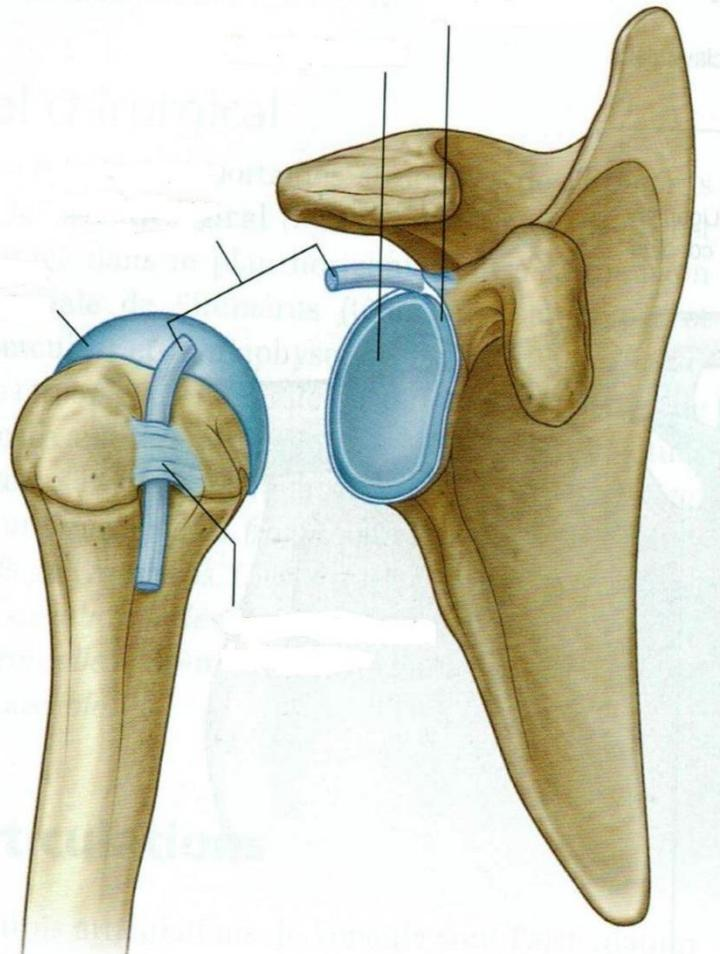

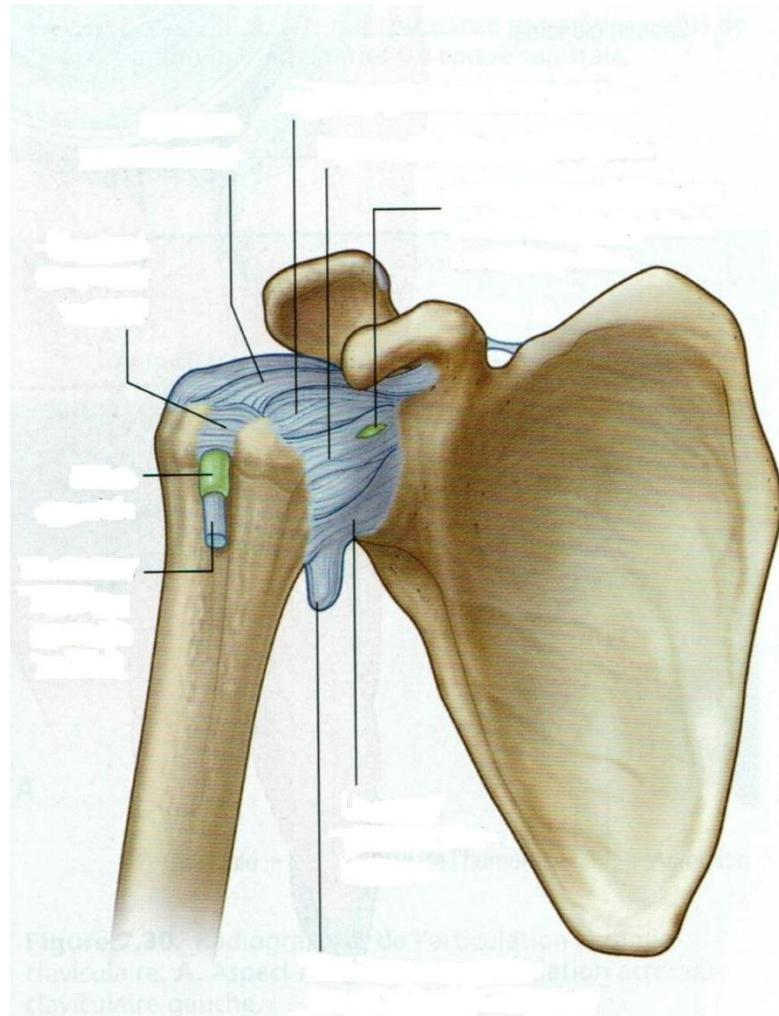

Arthrologie – gléno-humérale / Myologie



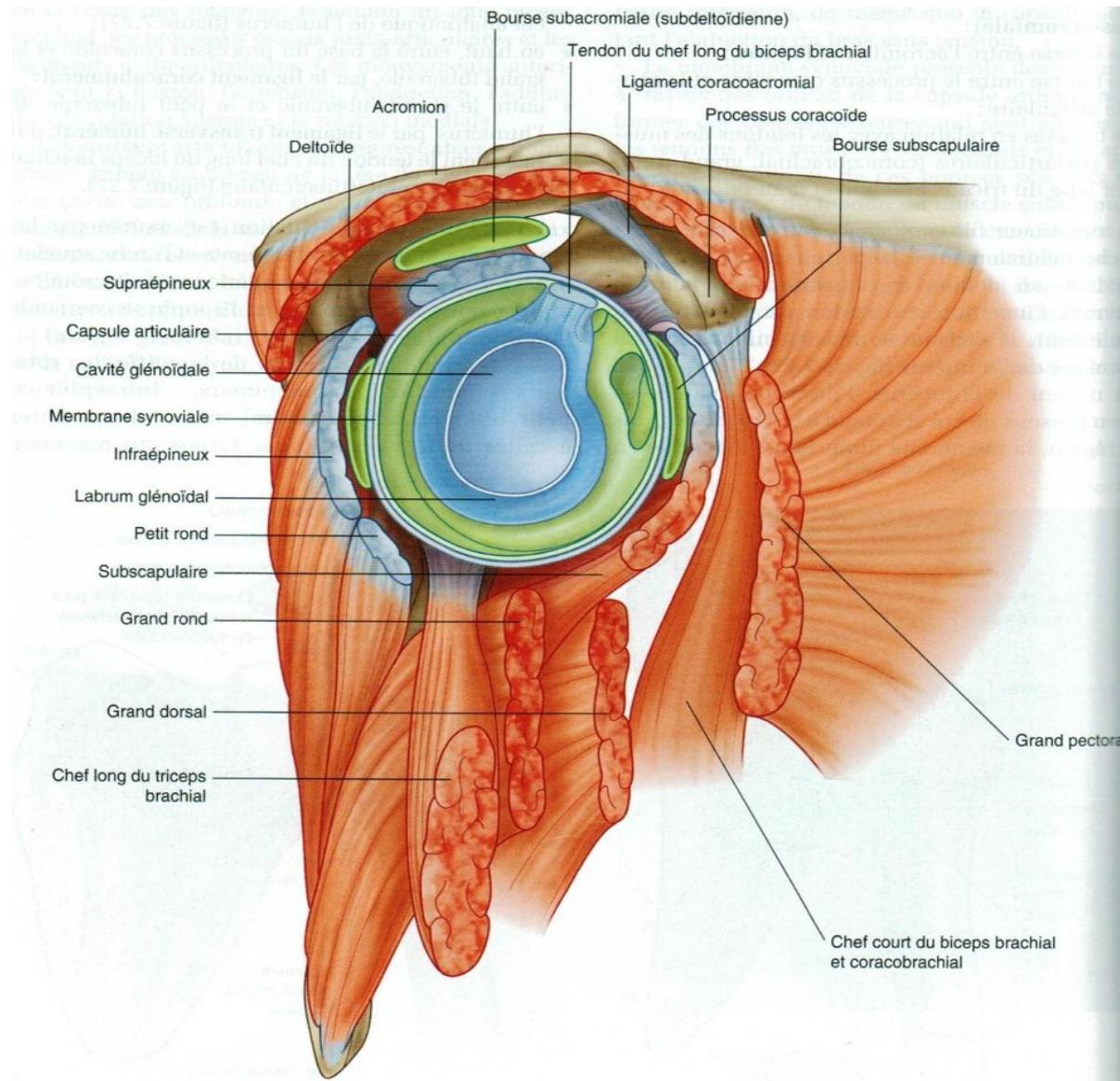

Myologie – gr. post : en avt scapula



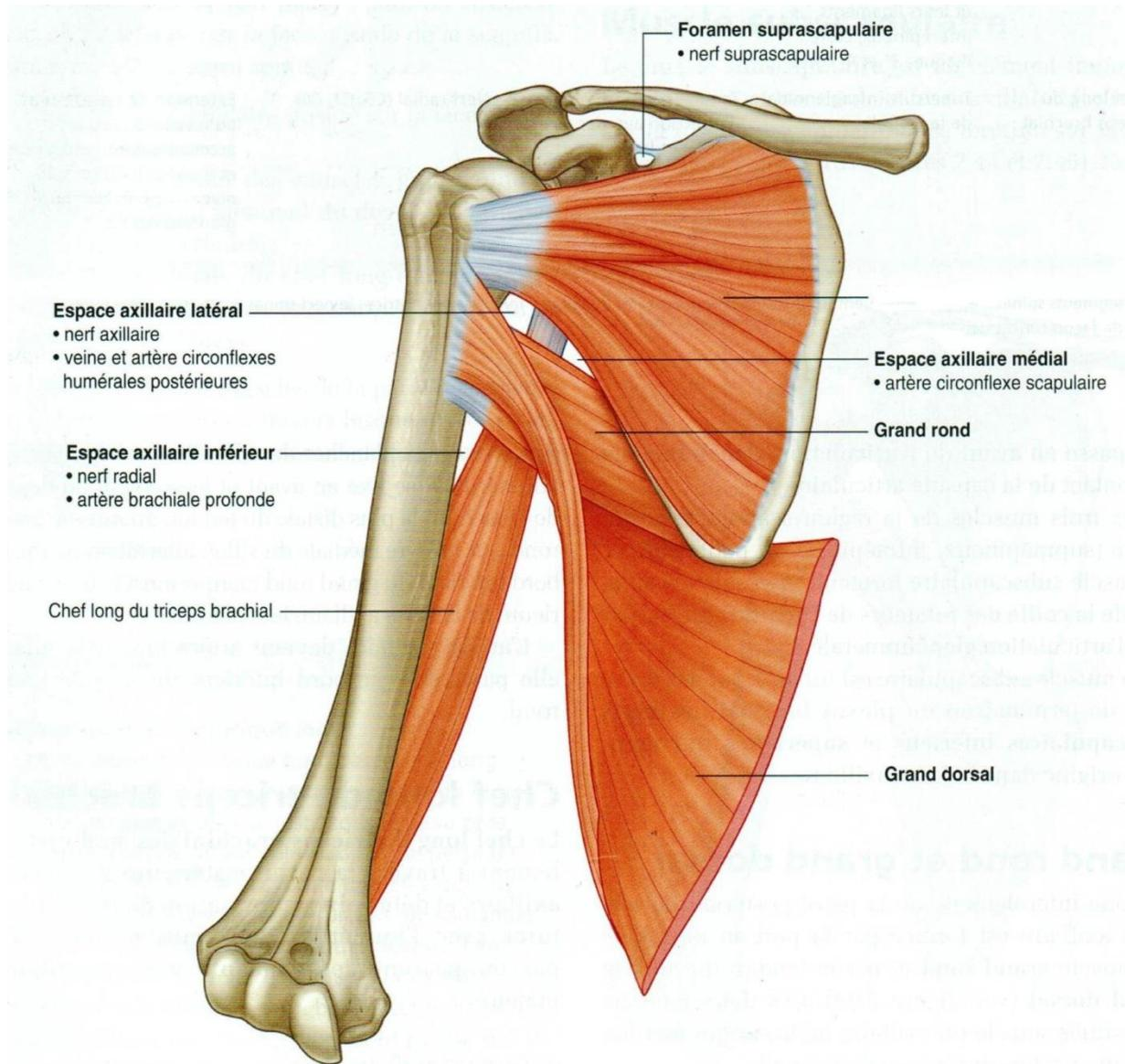

Myologie – gr. post / plan prof



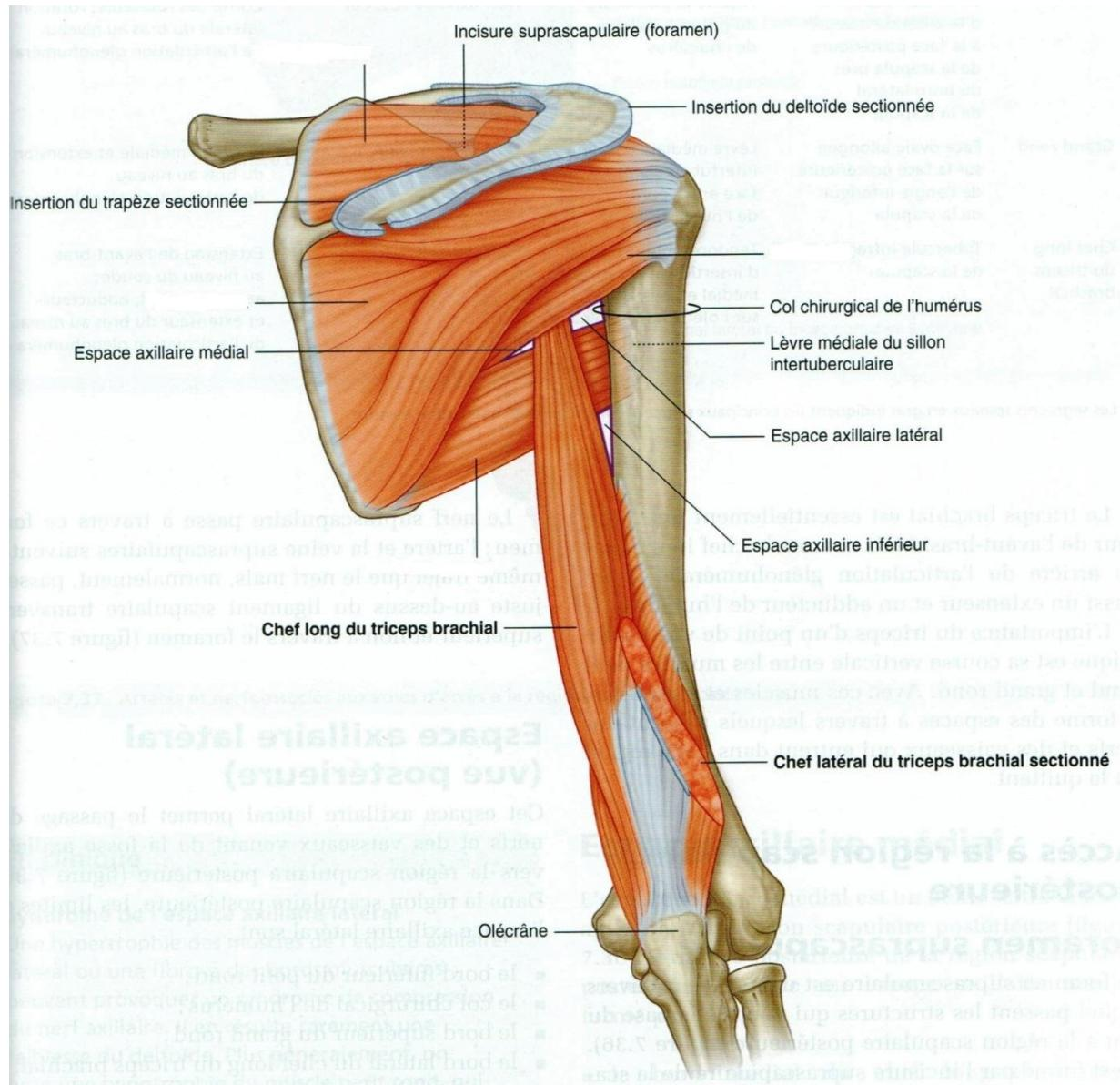

Myologie – gr.post / plan moy et super



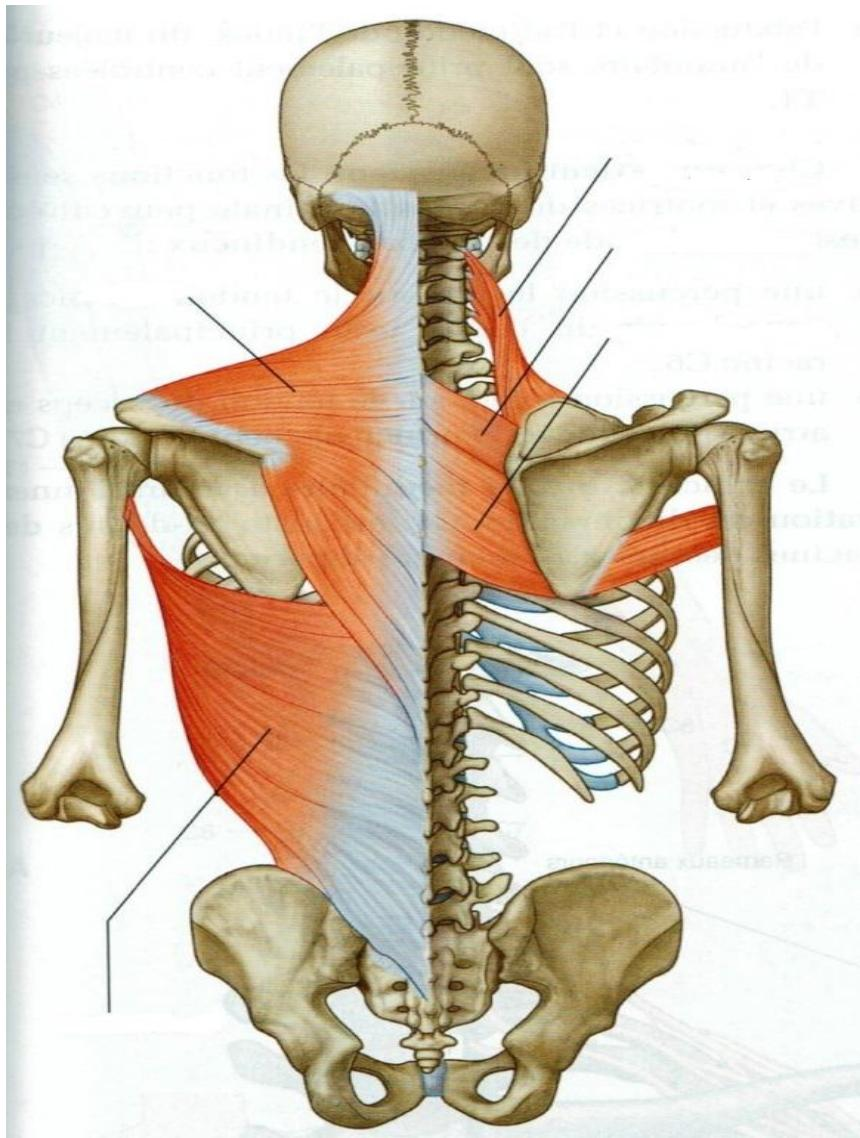

Myologie – gr.ant / plan prof et super



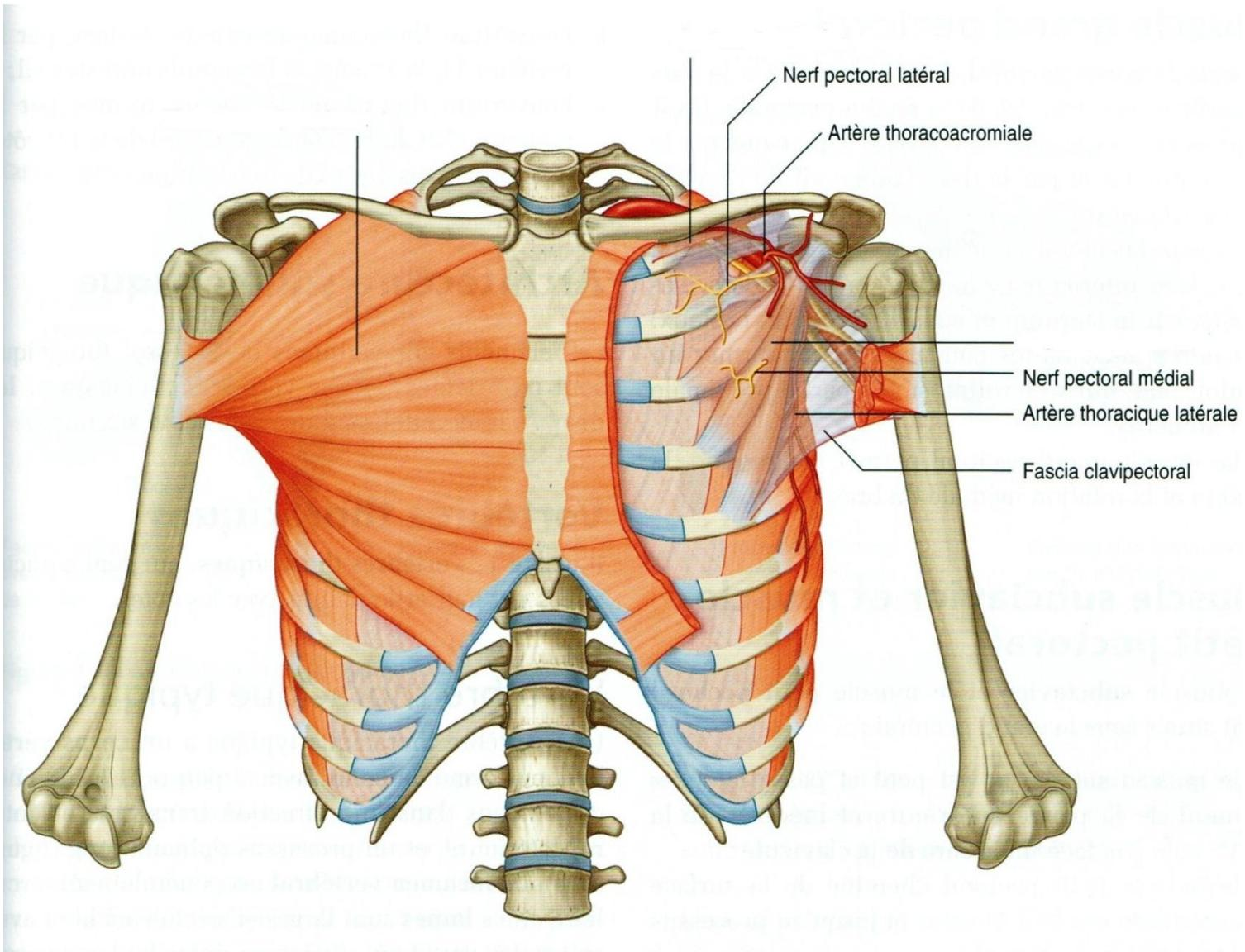

Myologie – gr.ant / plan prof et super



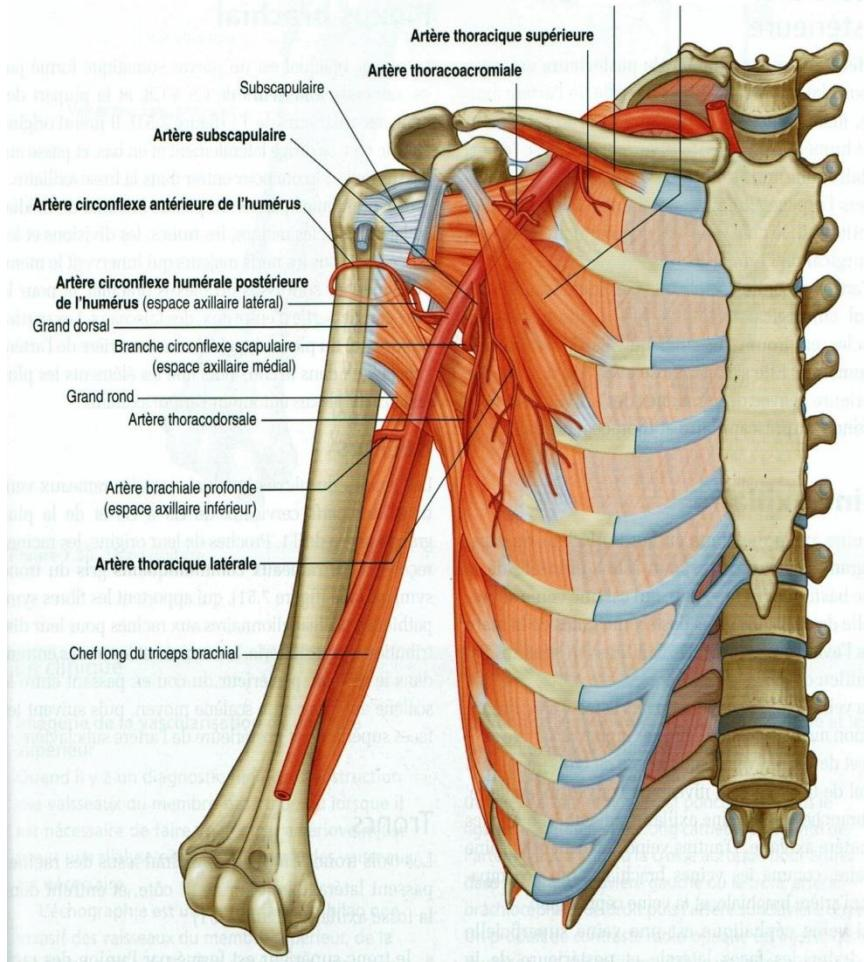

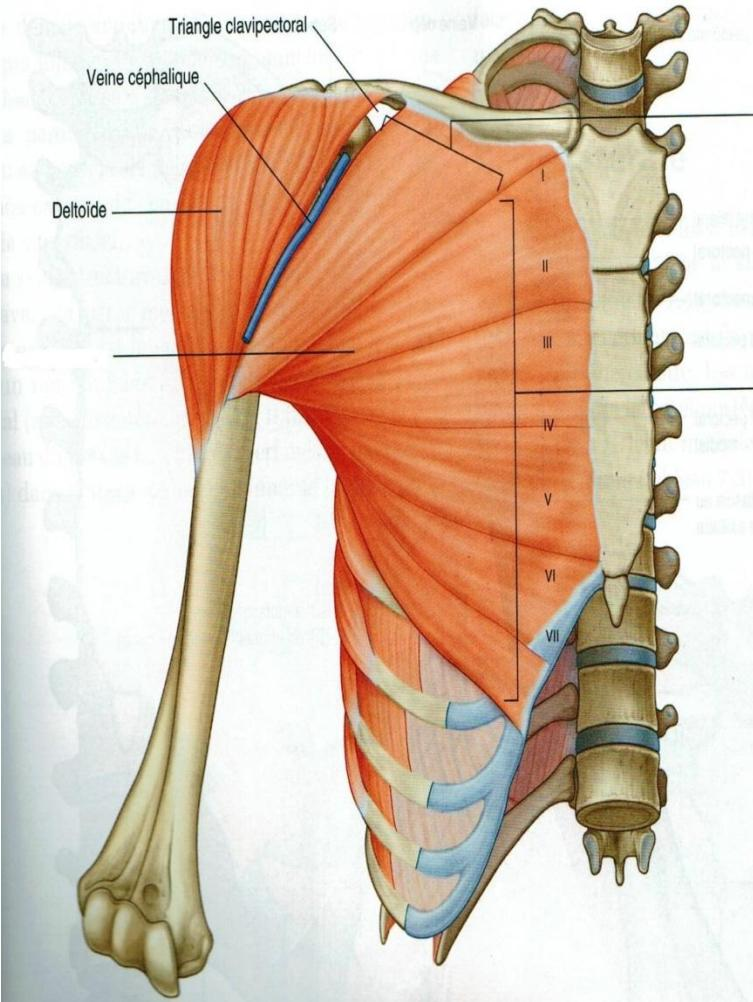

Myologie – gr.lat



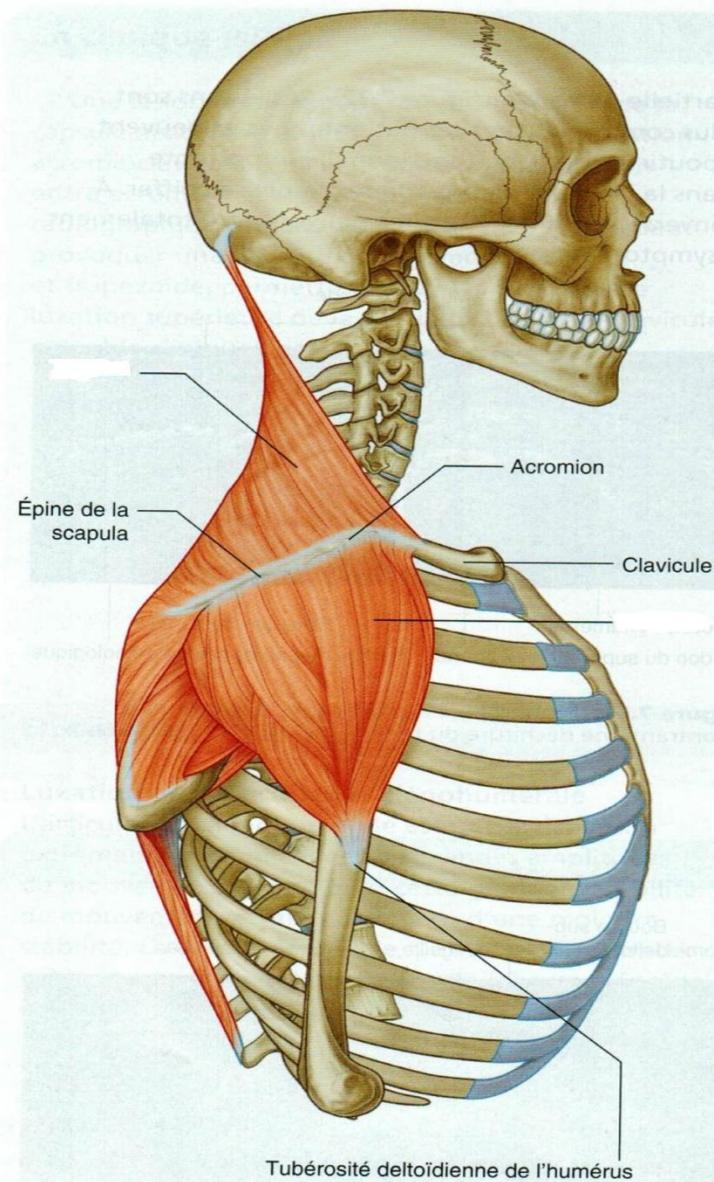

Myologie – gr.méd

